

# Unclassified hepatic hepatocellular adenoma in men still a diagnosis by exclusion: Case report and review of the literature.

sana landolsi<sup>1</sup>, Dhaker Touati<sup>1</sup>, Marwa Idani<sup>1</sup>, Raouf Ben Othmen<sup>1</sup>, Rahma Youssfi<sup>1</sup>, Fahd Khfacha<sup>1</sup>, Anis BelHadj<sup>1</sup>, and Faouzi Chebbi<sup>1</sup>

<sup>1</sup>University of Tunis El Manar Faculty of Medicine of Tunis

December 14, 2022

## Abstract

Unclassified hepatic hepatocellular adenoma in men is still a challenging entity regarding clinical manifestations, diagnosis, and treatment as in our case. It still need more investigations determining their characteristics, risk of complications and malignant transformation in order to improve their therapeutic care.

## Introduction

Unclassified hepatic hepatocellular adenoma in men is still a challenging entity regarding clinical manifestations, diagnosis, and treatment [1]. It constitutes a not well-defined hepatic adenoma subtype [1].

The aim of this case report and the literature review was to focus upon this rare tumor in order to improve its therapeutic care. The work has been reported in line with SCARE criteria [2].

## Case report

A 17-years old man, with a personal history of appendectomy in 2019 via McBurney's incision. No familial medical history was noticed. He complained about a right abdominal pain lasting for few months. No use of steroids was related. Physical examination revealed a tender oblong-shaped mass, located in the right abdomen, mobile with breathing. It was 11 cm in diameter. His body mass index was 21.2 kg/m<sup>2</sup>. Blood tests were within normal ranges especially alpha foeto-protein, cancer antigen 19-9, and carcino-embryonic antigen. Abdominal ultrasound showed a heterogenous isoechoic mass of the segment 5 with an exophytic growth. Abdominal computed tomography revealed the existence of three lesions localized in segments 8, 6, and 5. These lesions were 5, 2, and 11 cm in diameter respectively. These masses were heterogenous isodense spontaneously with slight contrast up take at the arterial phase and becoming iso-dense at portal and late phases (Figure 1). Magnetic resonance imaging demonstrated an exophytic lesion with a heterogenic signal (Figure 2). Its center has a hypersignal in T2 phase and a hyposignal in T1 signal without a significant contrast uptake at delayed phase. The other lesions localized in segments 8 and 6 showed hyposignal T2-weighted sequences, isosignal T1-weighted sequences, and a signal drop for in phase and out of phase sequences. Slight intake of contrast was described at the late phase.



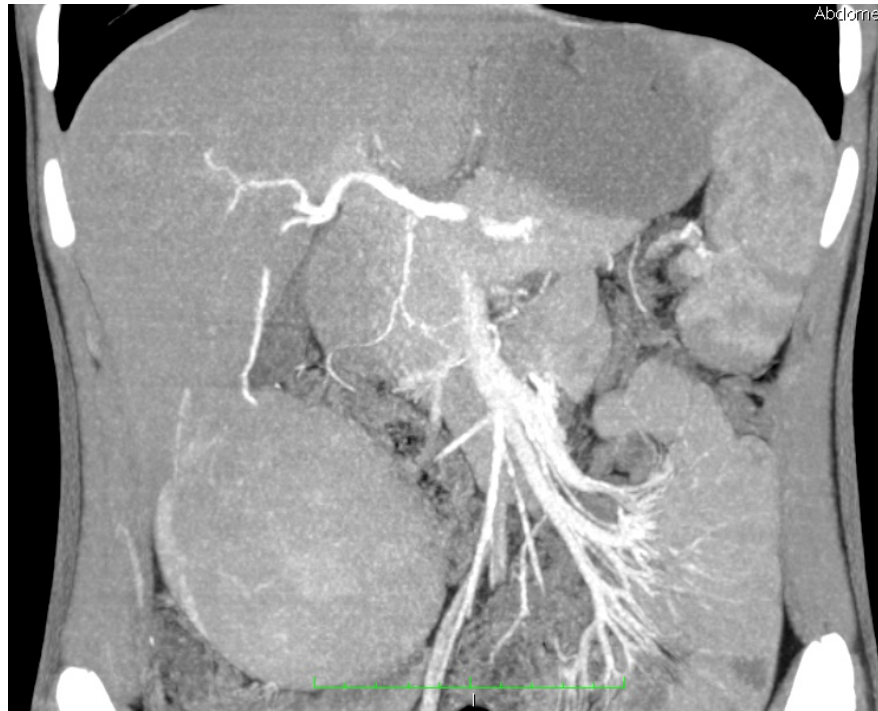

Figure 1. Computed tomography reconstructions showing the two largest lesions. One lesion of 11 cm in diameter exophytic (red arrow) located in segment 5 and close to the middle hepatic vein. The other lesion was located in segment 8 close to portal veins (blue arrow).





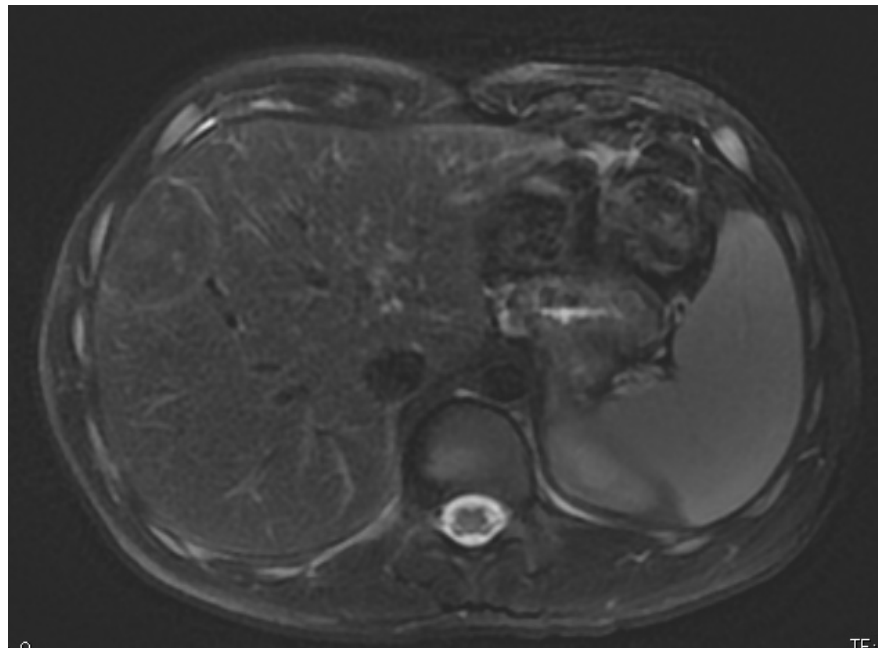

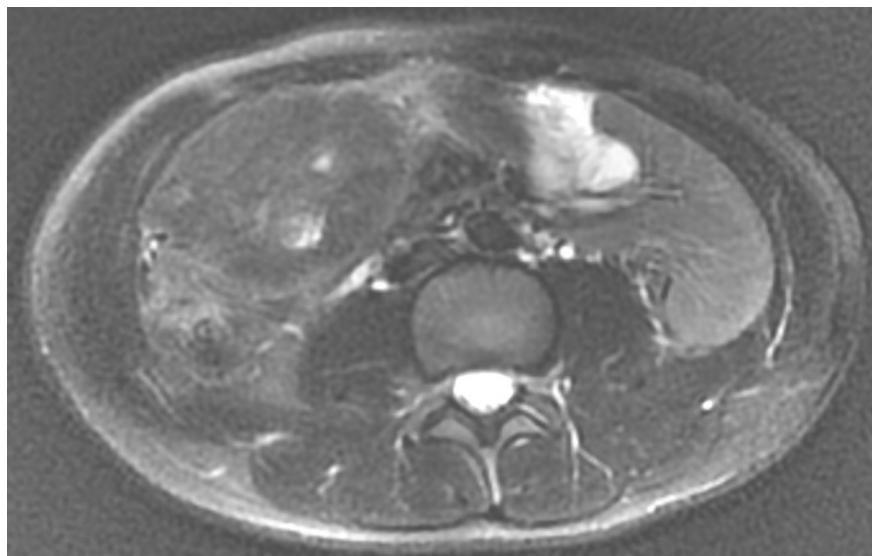

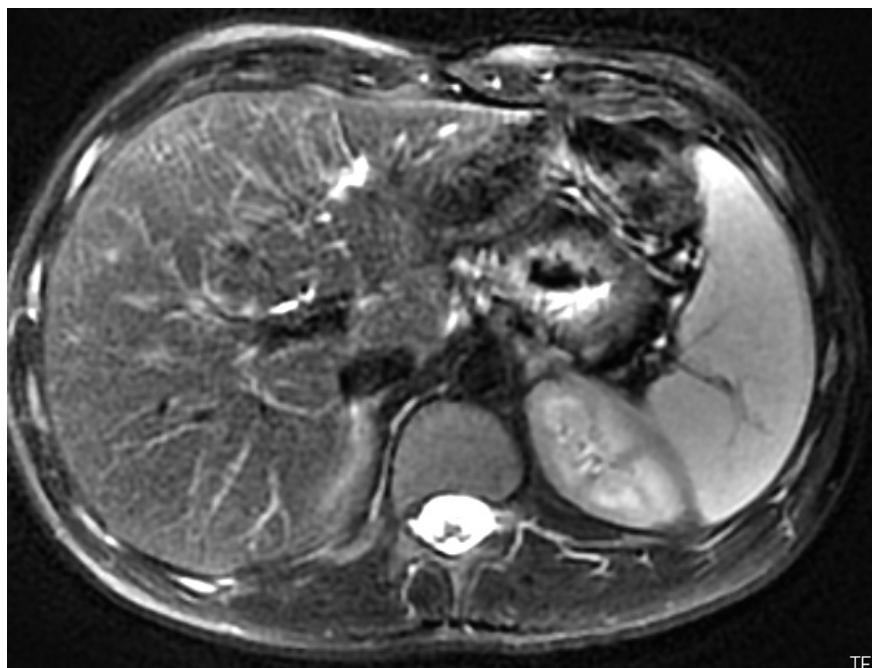

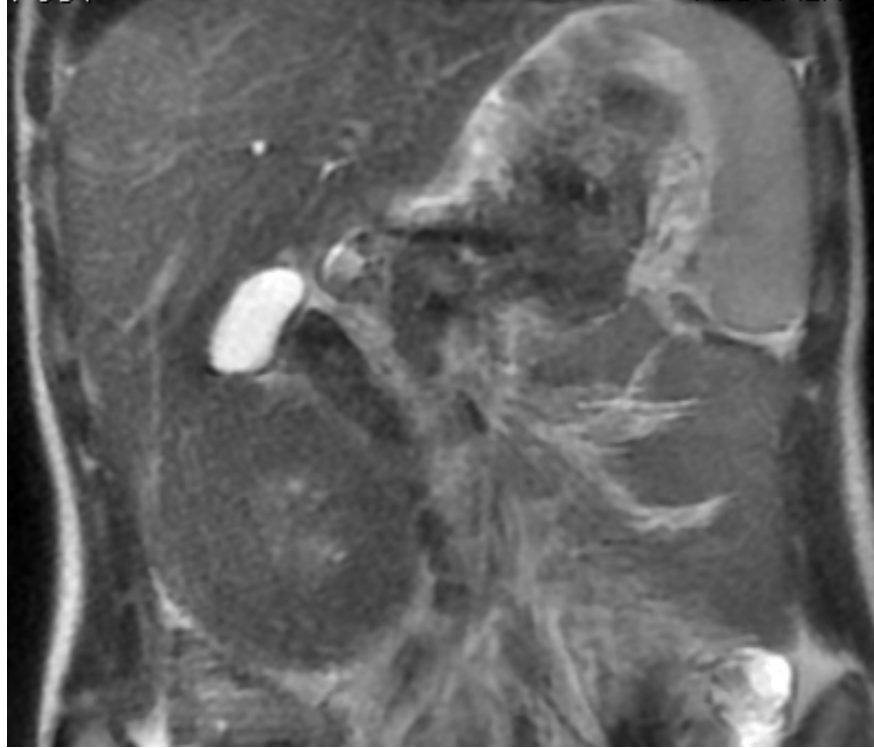

Figure 2. Magnetic resonance imaging at T2-weighted sequences demonstrating bleeding in the exophytic lesion (arrow) with slight contrast intake for the masses.

Since these radiological features weren't conclusive, a percutaneous biopsy was performed revealing a hepatocellular adenoma without precision of the subtype. No malignant signs were noticed. The surgical treatment was carried out because of the bleeding complication, the diameter above 5 cm, and the male gender. A Makuuchi incision was done. Per-operatively, eight lesions in the right hepatic lobe were noticed (Figure 3). A right hepatectomy was carried on in two stages because the future remanent liver was insufficient. The first stage corresponded to a wedge resection of the exophytic lesion since it was bleeding with a right portal vein ligation and alcoholization (Figure 4).





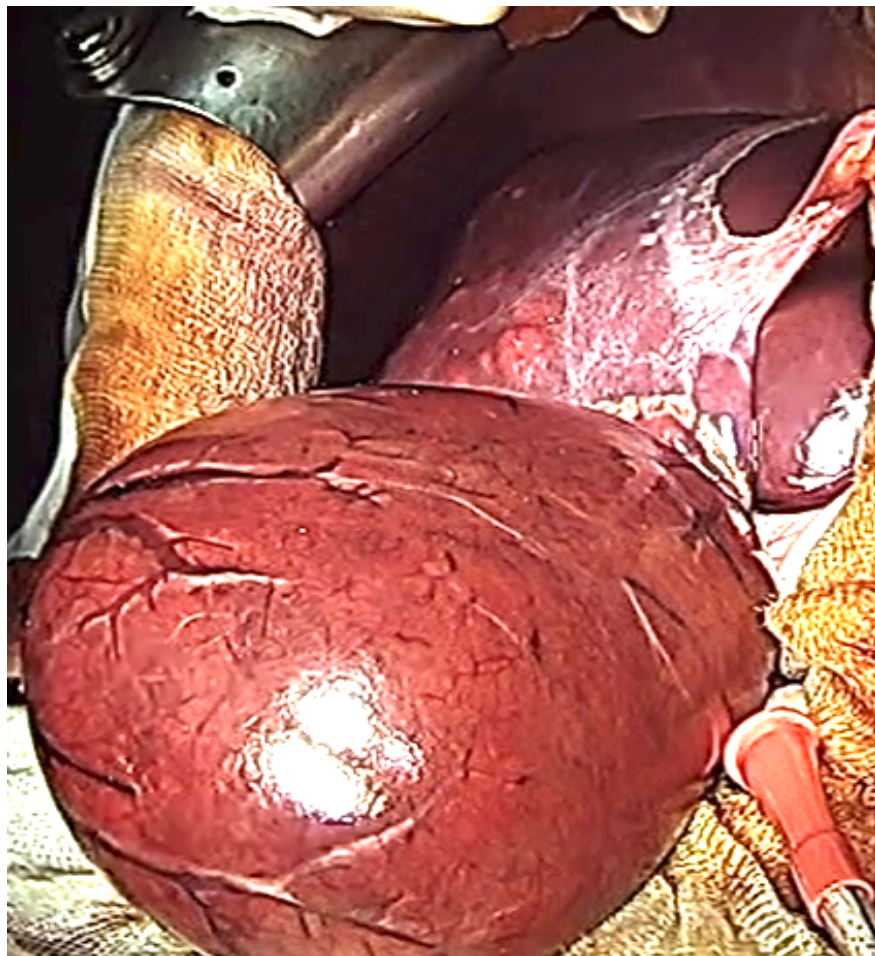

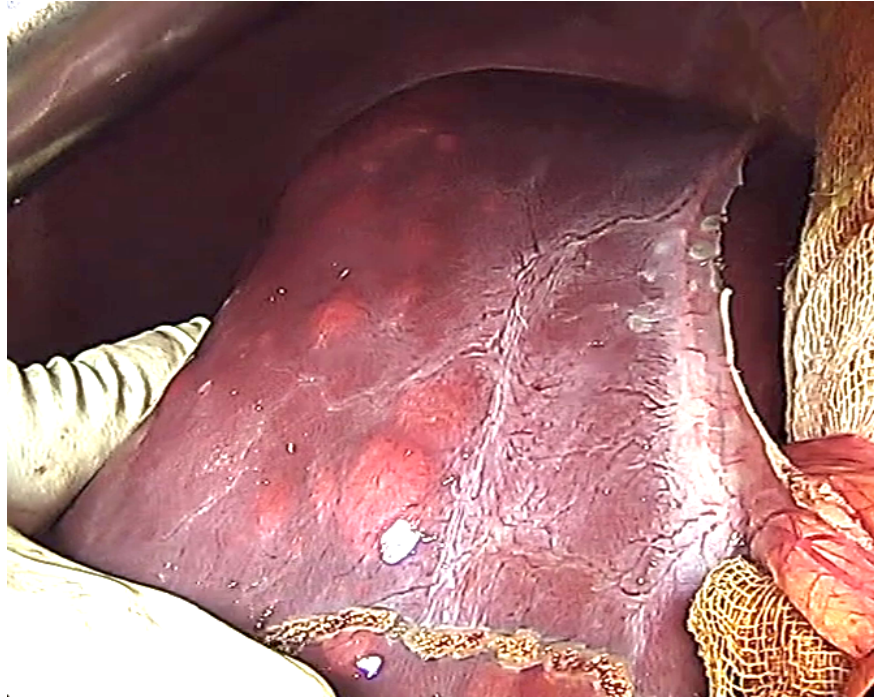

Figure 3. Per-operative view revealing the existence of eight lesions: the three described by radiological imaging and five others superficial, with diameters of 1-2 cm located in the right hepatic lobe.

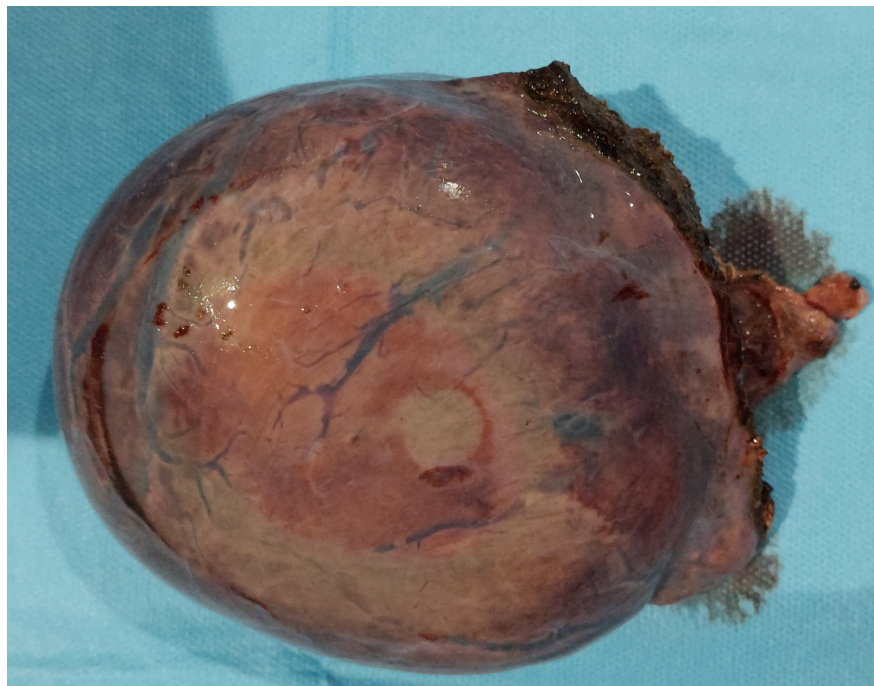

Figure 4. Per-operative view of the exophytic lesion after resection. Notice the hypervascularization (white arrow) and the bleeding (blue arrow).

The postoperative course was uneventful. A computed tomography performed one month after the second stage demonstrated a sufficient hypertrophy of the remaining liver over 1% of the corporal weight allowing the performance of the right hepatectomy. The histopathological exam with immunochemistry staining concluded to unclassified hepatocellular adenoma. No malignant signs were described. No relapse was noticed after a close follow-up at the outpatient department.

## Discussion

Our case illustrated an exceptional benign tumor in male gender referred as unclassified hepatocellular adenoma [1]. It demonstrated four particularities. Firstly, no risk factors were reported for this young man. Secondly, the diagnosis was challenging requiring percutaneous biopsy since radiological features weren't able to differentiate this tumor from other liver tumors in one hand and from the other hepatocellular adenoma subtypes. Thirdly, MRI didn't diagnose all the present lesions leading to per-operative strategy modification and a challenging postoperative surveillance. Lastly, surgical indication was the bleeding complication for the exophytic lesion as well as the malignant transformation risk due to male gender, exophytic growth, and size of the largest tumor above 5 cm.

Unclassified hepatocellular adenoma accounted for 5 to 10% of all hepatocellular adenomas [3,4]. It occurred in non-cirrhotic livers [5]. As in our case, non-specific abdominal pain constituted a revealing circumstance [5]. Elsewhere, clinical manifestations varied from the absence of clinical signs in 50% cases to acute symptoms due to tumor rupture or bleeding [5,6].

Unclassified hepatocellular adenoma was characterized by the absence of mutations and specific mRNA as molecular definition which translated into the absence of risk factors, specific clinical manifestations, histopathological aspects, and immune staining [4,7]. Thus, it is still a diagnosis by exclusion. Unlike women in whom oral contraceptives were incriminated for the development of hepatocellular adenomas, in men several factors were reported: metabolic syndrome, glycogen storage disease type 1a, familial adenomatous polyposis, and exposure to androgens [8]. These factors varied according to hepatocellular adenoma subtypes. In fact, female gender, obesity, diabetes mellitus, and hepatic steatosis were encountered in inflammatory hepatocellular adenoma representing 40-50% cases [4]. Female gender with oral contraceptives intake were associated to hepatocyte nuclear factor-1-alpha-mutated hepatocellular adenoma [4]. This subtype accounted for 30-40% cases [4]. In regards to  $\beta$ -catenin-mutated hepatocellular adenoma and unclassified hepatocellular adenoma, male gender constituted a predictive factor [4]. It was associated to glycogen storage disease, androgen use, and familial adenomatous polyposis for  $\beta$ -catenin-mutated hepatocellular adenoma encountered in 10-20% cases [4].

Unclassified hepatocellular adenoma etiopathogeny is still not well understood [4,7] while it was well established for the other subtypes: IL6/JAK/STAT pathway activating mutations, inactive biallelic mutations of hepatocyte nuclear factor 1 $\alpha$ , and  $\beta$ -catenin mutations for inflammatory hepatocellular adenoma, hepatocyte nuclear factor-1-alpha-mutated hepatocellular adenoma, and  $\beta$ -catenin-mutated hepatocellular adenoma respectively [9]. More recent subtypes were described:  $\beta$ -catenin-mutated hepatocellular adenoma exon 3,  $\beta$ -catenin-mutated hepatocellular adenoma exon 7-8, and sonic hedgehog-activated tumor. Hence, six subgroups have been determined so far and counting [10]. The latter constituted 5% of hepatic adenomas and 50% of unclassified subtype [11]. It was characterized by somatic fusion of inhibin beta E subunit and GLI1 responsible for GLI1 overexpression [11].

These mutations translated into radiological and histopathological features allowing in one hand the differentiation of hepatic adenoma from other liver tumors and in the other hand to distinguish between the hepatic adenoma subtypes. Since the risk of complications and malignant transformation depended on the subtype of hepatocellular adenoma and guided the treatment modalities, reliable radiological features were needed. Magnetic resonance imaging with hepatobiliary contrast constituted the most sensitive radiological tool [12]. Hyperintensity on T2-weighted images associated with atoll sign was in favor of inflammatory hepatocellular adenoma with an area under the curve, a sensitivity, and a specificity of 0.953, 85-88%, and 88-100% respectively [13]. Intra-tumoral fat was observed in 17% cases [14]. It was focally distributed versus

a diffuse distribution for hepatocyte nuclear factor-1-alpha-mutated hepatocellular adenoma [14] as well as hypointensity associated to steatosis with an area under the curve of 0,957 [14]. Hyperintensity along with central scar was in favor of  $\beta$ -catenin-mutated hepatocellular adenoma with an area under the curve of 0,903 [14]. In front of doubtful diagnosis, percutaneous biopsy may be useful as in our case [15]. In disagreement with the literature, magnetic resonance imaging was unable to bring out numerous superficial lesions in the right hepatic lobe for our case may be secondary to the superficial localization and the small size. This multifocality was reported in 20 to 50% cases [11].

The described radiological features corresponded to histopathological characteristics allowing to differentiate between the subtypes. For the unclassified subtype, no clear histological and immunohistochemical staining were observed [16] while the overexpression of serum amyloid A, the lack of liver fatty acid-binding protein, and C-reactive protein, as well as the diffuse glutamine synthetase and nuclear  $\beta$ -catenin expressions were in favor of inflammatory hepatocellular adenoma, hepatocyte nuclear factor-1-alpha-mutated hepatocellular adenoma, and  $\beta$ -catenin-mutated hepatocellular adenoma respectively [9]. Other markers may be needed in order to define a new subgroup arising from this still unclassified as the case reported with histological brown pigment deposition [16].

The high risk of malignant transformation especially in male gender led to proposing liver resection: 47% in male gender versus 4% in female gender [1]. The other predictive factors for malignant transformation were exogenous steroids prolonged intake, obesity, metabolic syndrome, a tumor size over 5 cm as in our case, type 1a glycogen storage disease, and beta-catenin activation in exon 3 [10,15]. Surgical resection is still a cornerstone for the treatment of such tumors especially in case of bleeding risk: diameter superior or equal to 3.5 cm, visualization of lesional arteries, left lateral liver location, and exophytic growth as for our case [17]. Laparoscopic resection is considered more and more as an alternative to laparotomy with equivalent results in terms of mortality, morbidity, and relapse [18].

As in our case, it can be life-threatening because of arterial bleeding reported in 20-40% cases especially in sonic hedgehog subtype [10]. Transarterial embolization may be carried out but can be challenging in case of several small feeding vessels [14]. Hence, surgery remained an effective treatment in such complications as in our patient [18]. For non-complicated hepatocellular adenoma smaller than 5 cm, trans arterial embolization may constitute a mini-invasive alternative to surgery especially for young patients with cosmetic outcomes [19].

## Conclusions

Unclassified hepatocellular adenomas need more investigations determining their characteristics, risk of complications, and malignant transformation in order to improve their therapeutic care. It is still a diagnosis by exclusion.

## Acknowledgements:

For all authors, no COI/Disclosure and Funding/Support to declare. I have received no funding for this study.

## Informed consent

Written informed consent was obtained from the patient for publication of this case report and accompanying images. A copy of the written consent is available for review by the Editor-in-Chief of this journal on request.

## References:

1. Herman P, Fonseca GM, Kruger JAP, Jeismann VB, Coelho FF. Guidelines for the Treatment of Hepatocellular Adenoma in the Era of Molecular Biology: An Experience-Based Surgeons' Perspective. *J Gastrointest Surg* 2021;25(6):1494-502.
2. Agha RA, Borrelli MR, Farwana R, Koshy K, Fowler A, Orgill DP, For the SCARE Group. The SCARE 2018 Statement: Updating Consensus Surgical CAse REport (SCARE) Guidelines. *Int J Surg* 2018;60:132-6.



3. Fukayama M, Paradis V, Park YN, Schirmacher P. WHO Classification of Tumours of the Digestive System. 8. Tumours of the liver and intrahepatic bile ducts. Fifth ed. Geneva: World Health Organization; 2019.
4. European Association for the Study of the Liver. EASL Clinical Practice Guidelines on the management of benign liver tumours. *J Hepatol* 2016;65:386-98.
5. Mounajjed T. Hepatocellular adenoma and Focal nodular Hyperplasia. *Clin liver Dis* 2021;17(4):244-8.
6. Neves Sousaa CM, de Sousa Cartaxoa R, Schuler Honorio R, Rego Coelho G, Rego Coelho C, Miranda Gadelhaa PM, et al. Hepatocyte Nuclear Factor 1 $\alpha$ -Mutated Hepatocellular Adenomas: An Atypical Presentation. *Case Rep Gastroenterol* 2017;11:637-42.
7. Vincenzo K. Wong VK, Fung AW, Elsayes KM. Magnetic resonance imaging of Hepatic adenoma subtypes. *Clin liver Dis* 2021;17(3):113-8.
8. Wong VK, Fung AW, Elsayes KM. Magnetic resonance imaging of Hepatic adenoma subtypes. *Clin liver Dis* 2021;17(3):113-8.
9. Beaufrere A, Paradis V. Hepatocellular adenomas: review of pathological and molecular features. *Hum Pathol* 2020.<https://doi.org/10.1016/j.humpath.2020.11.016>.
10. Védie AL, Sutter O, Zioli M, Nault JC. Molecular classification of hepatocellular adenomas: impact on clinical practice. *Hepat Oncol* 2018;5(1):HEP04.
11. Garcia-Buitrago MT. Advances in hepatology. *Gastroenter Hepatol* 2017;13(12):740-3.
12. Bieze M, van den Esschert JW, Nio CY, Verheij J, Reitsma JB, Terpstra V, et al. Diagnostic accuracy of MRI in differentiating hepatocellular adenoma from focal nodular hyperplasia: prospective study of the additional value of gadoxetate disodium. *AJR* 2012;199:26-34.
13. Auer TA, Fehrenbach U, Grieser C, Penzkofer T, Geisel D, Schmelzle M, Muller T, Blaker H, Seehofer D, Denecke T. Hepatocellular adenomas: is there additional value in using Gd-EOB-enhanced MRI for subtype differentiation? *Eur Radiol* 2020;30:3497-506.
14. van Aalten SM, Thomeer MG, Terkivatan T, et al. Hepatocellular adenomas: correlation of MR imaging findings with pathologic subtype classification. *Radiology* 2011;261:172-81.
15. Koya Y, Suzuki T, Tai M, Ichii O, Matsuhashi N, Ejiri Y, et al. Inflammatory Hepatocellular Adenoma with Elevated Serum Protein Induced by Vitamin K Absence/Antagonist-II in Adult Males. *Intern Med* 2019;58:1739-46.
16. Hoshino K, Harimoto N, Muranushi R, Hagiwara K, Yamanaka T, Ishii N, et al. Unclassified hepatocellular adenoma with histological brown pigment deposition and serum PIVKA-II level elevation: a case report. *Surg Case Rep* 2020;6:94.
17. Fodor M, Primavesi F, Braunwarth E, Cardini B, Resch T, Bale R, et al. Indications for liver surgery in benign tumours. *Eur Surg* 2018;50:125-31.
18. Kim SM, Hwang S, Ahn CS, Kim KH, Moon DB, Ha TY, et al. Clinicopathological features and post-resection outcomes of hepatocellular adenoma. *Ann Hepatobiliary Pancreat Surg* 2021;25:25-33.
19. van Rosmalen BV, Klompenhouwer AJ, Jaap de Graeff J, Haring MDP, de Meijer VE, Rifai L, et al. Safety and efficacy of transarterial embolization of hepatocellular adenomas. *BJS* 2019;106:1362-71.

#### Hosted file

Figure 1.docx available at <https://authorea.com/users/566278/articles/613009-unclassified-hepatic-hepatocellular-adenoma-in-men-still-a-diagnosis-by-exclusion-case-report-and-review-of-the-literature>

#### Hosted file

Figure 2.docx available at <https://authorea.com/users/566278/articles/613009-unclassified-hepatic-hepatocellular-adenoma-in-men-still-a-diagnosis-by-exclusion-case-report-and-review-of-the-literature>

#### Hosted file

Figure 3.docx available at <https://authorea.com/users/566278/articles/613009-unclassified-hepatic-hepatocellular-adenoma-in-men-still-a-diagnosis-by-exclusion-case-report-and-review-of-the-literature>

hepatic-hepatocellular-adenoma-in-men-still-a-diagnosis-by-exclusion-case-report-and-review-of-the-literature

### Hosted file

Figure 4.docx available at <https://authorea.com/users/566278/articles/613009-unclassified-hepatic-hepatocellular-adenoma-in-men-still-a-diagnosis-by-exclusion-case-report-and-review-of-the-literature>