Diagnosis of hepatic Alveolar Echinococcosis with massive peritoneal seeding treated surgically; a case report.

Elisa Barraco¹, Irina Lazarenko², Nicola Trotta², Martina Pezzullo², Valerio Lucidi², and Céline Mathey²

July 24, 2023

Hosted file

Diagnosis of hepatic Alveolar Echinococcosis with massive peritoneal seeding treated surgically; a case available at https://authorea.com/users/642408/articles/656293-diagnosis-of-hepatic-alveolar-echinococcosis-with-massive-peritoneal-seeding-treated-surgically-a-case-report



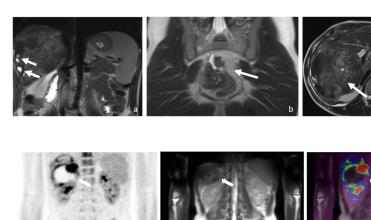

¹Hôpital Erasme

²Hopital Erasme

