



Figure 1



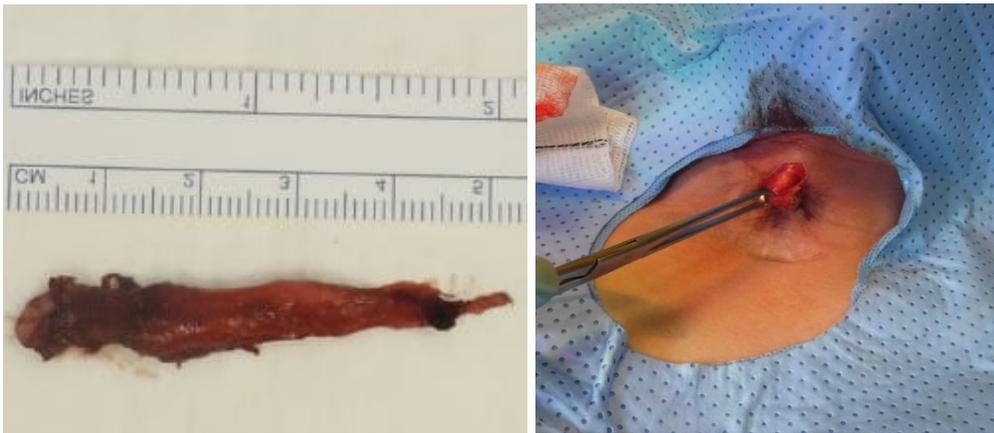

Figure 2 & 3



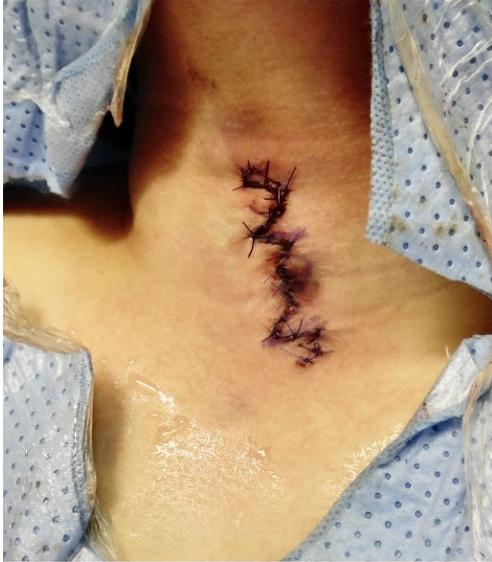

Figure 4

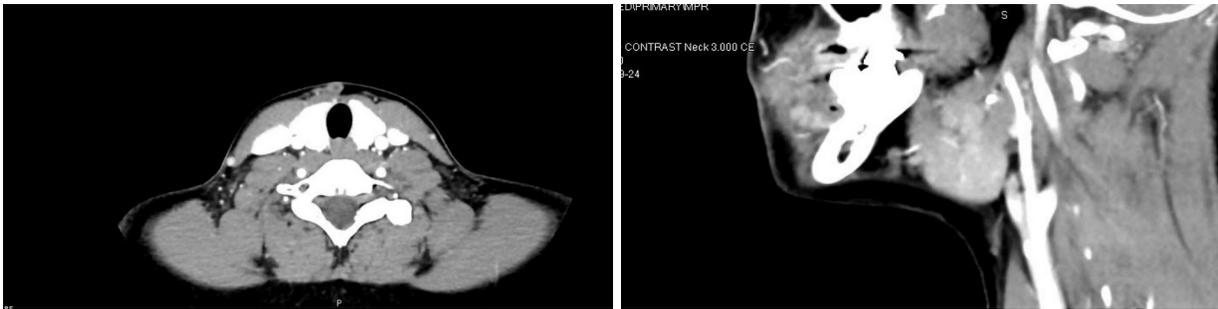

Figure 5 & 6

CT Neck with contrast - Focal skin defect representing post-traumatic scar based on the history seen in the anterior part of the neck at the level of thyroid gland, C6 vertebral level. A short sinus tract is seen extending from this scar, coursing superiorly in subcutaneous plane, for 2 cm and ending blindly in close relation to the anterior strap muscles. No definite internal extension into the larynx or pharynx