



a) Enlarged tongue

b) Base of the tongue

c) Dorsal surface of the tongue

Figure 1: Oral examination showing enlarged tongue with nodular, fluffy, white and infected pink-purple lesions on the superior and inferior aspects of the tongue.



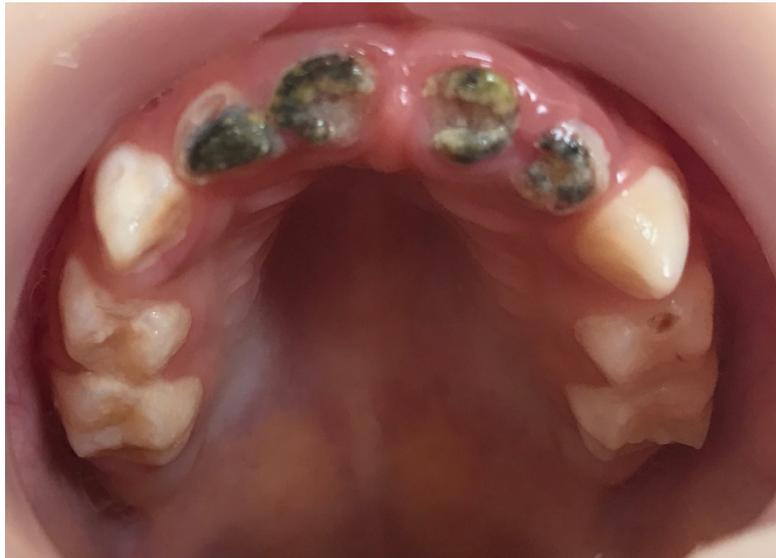

Figure 2: Intraoral examination showing maxillary primary incisors with extensive caries and active cavitated carious lesion on teeth 64.



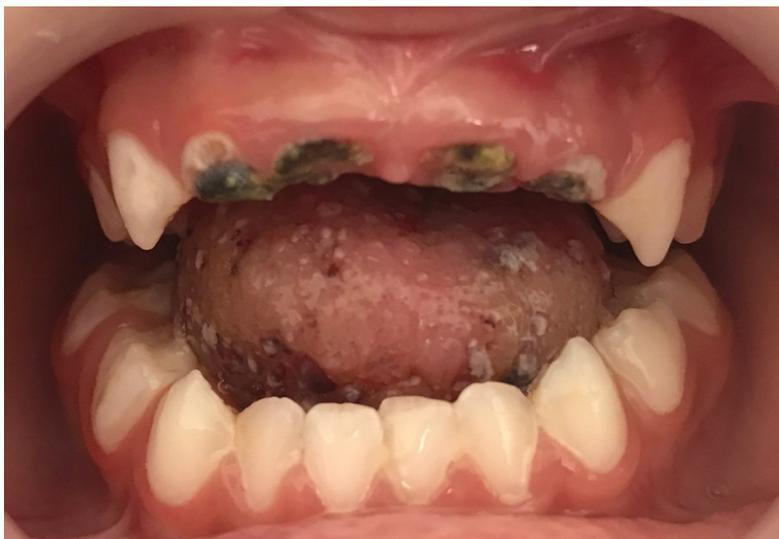

Figure 3: Intraoral examination showing anterior open bite.

Figure 4: Panoramic radiograph showing the presence of caries lesions the maxillary primary incisors.



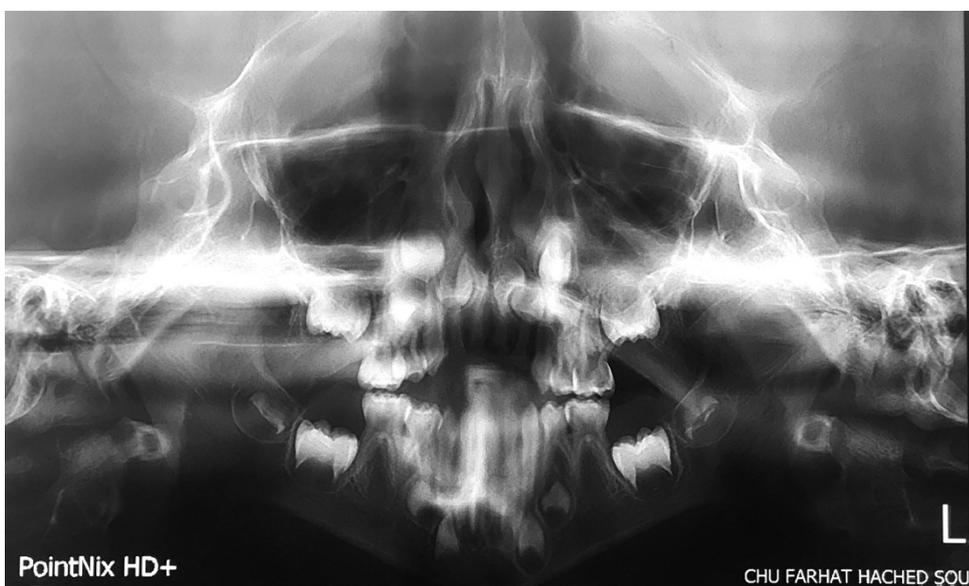

on



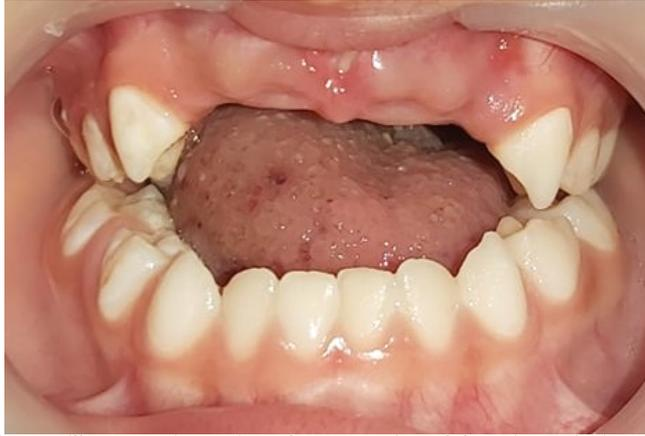

*Figure 5: Appearance of the maxillary anterior region after extraction of the primary incisor at three months follow-up.*